Pleuropulmonary Complication of Dengue: A case report with review of Literature Aditya Kumar Gautam*, Adesh Kumar**

*Assistant Professor, **Professor, Department of Respiratory Medicine, Uttar Pradesh University of Medical Science, Saifai, Etawah, Uttar Pradesh, India

Abstracts: Dengue is a febrile illness, disease of tropical areas, commonly encountered in India. Most of the infections are asymptomatic. The course of dengue infection varies from individual to individual and even in the same individual from time to time. The patient of dengue fever can present with a wide range of clinical manifestations from mild fever to life threatening Dengue Shock Syndrome (DSS) and severe Dengue Hemorrhagic Fever (DHF). Pleuro- Pulmonary complications involve parenchymal infiltration, pleural effusion (small, moderate, massive), pneumonitis, non-cardiogenic pulmonary oedema, hemorrhage-hemoptysis, acute respiratory failure. We report a case of 55 year old male who developed bilateral pleural effusion & pedal oedema and presented to us in acute respiratory failure, semiconscious and shock which was consistent with the diagnosis of Dengue Shock Syndrome. [Gautam A Natl J Integr Res Med, 2018; 9(6):68-71]

Key Words: Pleuro-Pulmonary complications, Dengue Shock Syndrome , Dengue Hemorrhagic Fever, Pleural Effusion

Author for correspondence: Dr.Aditya K. Gautam, Assistant Professor, Department of Respiratory Medicine, Uttar Pradesh University of Medical Science, Saifai, Etawah, Uttar Pradesh, India. E-mail: adityagautam02@gmail.com

eISSN: 0975-9840

Introduction: With more than one-third of the world's population living in areas at risk for infection, dengue virus is a leading cause of illness and death in the tropics and subtropics^{1,2}. As many as 400 million people are infected yearly. Dengue is caused by any one of four related viruses transmitted by mosquitoes. There are not yet any vaccines to prevent infection with dengue virus and the most effective protective measures are those that avoid mosquito bites. When infected, early recognition and prompt supportive treatment can substantially lower the risk of medical complications and death. Symptomatic infection rangefrom mild fever to life threatening shock (Dengue Shock Syndrom) and Dengue Hemorrhagic fever. More than 50% of chest X-rays in dengue hemorrhagic fever shows abnormality. Most common presentation begin with day 3 with pleural infiltration and small pleural effusion as major findings. Other complication include non-cardiogenic pulmonary oedema, pneumonitis, hemoptysis, ARDS, encephalitis.

Case Report: A 55years male patient presented with fever of moderate to high grade, Cough initially dry but later associated with expectoration, generalized body ache, decrease appetite & generalized weakness for last 1 month. He was also having few episode of steaking of blood in sputum for 2-3 days,15 days back. Patient was suffering from grade IV breathlessness and cough with expectoration, pedal oedema, distension of abdomen, oliguria since 7 days. Patient did not give any history of

pain in abdomen, diarrhoea, vomiting, joint pain, chest pain, bleeding disorder, evening rise of temperature, night sweats, no history of any surgery, congenital heart disease, foul smelling urine, burning micturation, cold intolerance, palpitation, excessive sweating, facial oedema, polydypsia, polyuria, hypertension.

No other significant comorbidity and there is no history of drug consumption. He is a Principal in a school by occupation & he has no any addiction. No history of contact with tubercular patient, no any other significant family history. On general examination patient was semi-conscious & disoriented to time place & person with cold clammy skin, pulse feeble, febrile, tacheapnic, redness on bulber conjunctiva & pallor on papebral conjuctiva was present. Oral hygiene poor, no any blood stains in oral cavity. Pruritic rashes-present on forearm, abdomen & back,

Pedal edema was present. Cyanosis, Lymphadenopathy & Clubbing were absent.On systemic examination B/L Vesicular Breath sound , Intensity decreased on Rt. lower interscapular, Infrascapular & lower axillary area. Vocal resonance decreased on rt. Lower area. First and second heart sound heard, no murmur. Abdomen Soft, no organomegaly. Dengue serology positive for IgM, Periferal Blood smear for Malarial parasite negative, Widal test negative, S.HIV-nonreactive, Montoux test-negative. Sputum for AFB by smear examination was negative. Urine Examination: Colour- light yellow,pH - 5, Protien-Trace, Pus cells-2-3WBC/HPF, Crystals- negative,

Leucocyte Esterase-negative ,R.B.C. – negative. Chest X-ray P.A. view revealed right sided pleural effusion(Figure 1)

Figure 1: X-ray chest P.A. view

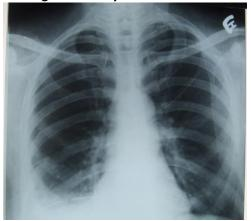

CECT Chest showed right sided pleural effusion with collapse of underling lung & minimal left sided pleural effusion. Colour Doppler done for

pedal oedema revealed normal compressibility and flow pattern with normal bilateral leg veins. No thrombus was detected. Thoracocentesis was done — 500cc straw coloured fluid was aspirated from right side, Turbidity- nil, Coagulum- nil, Protien- 3.0 mg/dl & Sugar- 90 mg/dl, pleural fluid ADA - 26.0 U/L, Pleural fluid AFB was negative, Pleural fluid culture was sterile. Pleural fluid cytology showed Total Cell Count-600/mm3, Lym. 75%, poly. 00%, Histiocytes-10% Mesothelial Cell nil, few R.B.C USG Abdomen Mild hepatomegaly with diffuse GB thickening with mural stratification, moderate right pleural effusion, minimal left pleural effusion & ascites.Patient was put on I/V antibiotics, I/V fluids were given after i/o charting according to volume status, I/V diuretics were given to manage symptoms of plasma leakage, Tab. Paracetamol For fever,Cough Suppresent & other sympatomatic treatment.

Table:1-Blood Investigation

PARAMETER	At admission	After 5 days	After 10 days	After 15 days	At Discharge
Hb% (g/dl)	11.30	11.70	11.5	11.9	10.30
PCV (%)	36.80	36.50	35.50	30.00	35.00
TLC (thou/mm3)	13.02	12.60	9.35	3.79	7.11
DLC (%)	P 81 L12 E0.2	P 77.80 L15	P 77.9 L13.8	P 75.70 L	P75.20 L15.30
	M 6.80	M 5.90 E1.30	E 1 M7	16.20 M6.80	M8.70 E0.80
				E1.30	
S. Bil. (mg%)	3.60	4.40	1.20	1.0	1.0
Platelets Counts	154.0	75.0	135	118.0	120
(thou/mm3)					
SGPT (IU/L)	1500	626	33	49	24
S. Creat.(mg%)	1.6	2.0	2.1	1.8	1.5
S. Proteins(gm%)	6.00	6.40	6.20	7.00	4.80
S. Albumin(gm%)	3.20	3.50	3.50	3.55	2.20
S. Globulin(gm%)	1.20	1.21	1.22	1.50	0.85
S. Na/k	129/2.8	129/4.7	133/4.43	137/3.5	138/4.4

Discussion: As the most important mosquitoborne viral disease affecting humans world-wide, dengue continues to be a major public health issue. It is endemic in more than 100 countries and causes an estimated 50 million infection annually world wide. Pulmonary complications seen rarely Include pulmonary infiltration and small pleural effusion as the major findings. Other complications include non cardiogenic pulmonary oedema, ARDS, hemorrhagehemoptysis, (platelet deficiency), pneumonitis, acute respiratory failure. These complications usually coincides with plasma leakage syndrome and thrombocytopenia, increase WBC Counts, enzymes.Generally there are increased liver

progressive changes in chest X-Ray in first week, with normalization of chest X-ray by day 14. Infiltration seen in dengue patients is generally because of bacterial infection or unknown mechanism.Pleural effusions are mainly transudative caused mainly by imbalance in hydrostatic and oncotic pressures mainly. Non cardiogenic pulmonary oedema is a common complication of fluid replacement in dengue patients. Hemorrhage may be multifactorial because of vasculopathy or platelet dysfunction, blood coagulation defects. Acute respiratory failure seen in dengue patients is a common complication of sepsis/ combination bacterial

69

infection. Risk factors for acute respiratory failure include

- (a) increased age because of decreased immunity and co-morbidity
- (b) pressure of multiple organ failure
- (c) there is also increased risk in patient with UGI bleedings, sepsis, increased AST, increased in ALT, increased BUN, increased creatinine.

Acute renal failure generally precedes acute failure. Thus respiratory pulmonary complications in dengue coincide with plasmaleakage syndrome namely pleural effusion, infiltration, pneumonitis, acute respiratory failure, ARDS, non-cardiogenic pulmonary oedema. Appropriate serum investigations with chest X-Rays with thoracocentesis may help in early diagnosis and management.

Dengue has been widely reported but pulmonary complications of dengue have been mentioned only in a few studies. Wiwanitkit studied magnitude of pulmonary pathology in fatal cases of dengue hemorrhagic fever in Thailand and found that almost all death cases had lung pathology³. A similar observation was also reported from Cuba³. Guzmán et al. noted that lung pathology could be seen in all fatal dengue cases in their study and the virus could be identified in lung of the death cases4. Wang et al have reported chest X-ray presentation in patients with dengue hemorrhage fever in which progressive changes in chest X-rays were seen in first week with normalization by the end of week⁵. second He also described respiratory failure in adult patients with dengue virus infection, (sepsis and combination bacterial infection as risk factors)4. Yeolekar ME et al had described dengue as a rare cause of febrile encephalopathy⁵. Nazish B et al have described haematological & biochemical indicators: increased liver enzymes and thrombocytopenia in DHF patients^{7,8}. Chin CW studied that More than 50% of these showed abnormalities after the 3rd day, with infiltration only and small the pleural effusion as major findings. Progressive changes during the first week and improvements during the second week observed in abnormal CXRs⁹. were Srikiatkhachorn A. et al.stdied that ultrasonographic evidence of plasma leakage was detected in DHF cases starting from 2 days before defervescence and was detected in some cases within 3 days after fever onset. Pleural effusion was the most common ultrasonographic

sign of plasma leakage (62% of DHF cases one day after defervescence)¹⁰.

Dengue patient described in our case report presented with typical history of fever with chills, myalgias with conjunctival redness and rash. He presented with features of plasma leakage namely pleural effusion, pedal oedema, ascites and hypotension. He presented to us in acute respiratory failure one of the complications of dengue. Dengue was confirmed by positive dengue serology, negative widal, PBF negative for malaria parasite negative. Pleural fluid was transudative. The patient presented with transudative ascites with mild hepatomegaly and deranged liver function test. All other causes of transudative effusion are ruled out by negative history & investigations. Thus pulmonary complications in dengue coincide with plasmaleakage syndrome namely pleural effusion, infiltration, pneumonitis, acute respiratory failure. ARDS, non-cardiogenic pulmonary oedema. Appropriate serum investigations with serial chest X-Rays with thoracocentesis may help in early diagnosis and management 11,12.

References

- Wiwanitkit V. Dengue fever: diagnosis and treatment. Expert Rev Anti Infect Ther 2010; 8(7):841-5
- 2. Gubler DJ. Epidemic dengue/dengue hemorrhagic fever as a public health, social and economic problem in the 21st century. Trends Microbiol. 2002;10:100–3
- 3. Wiwanitkit V. Magnitude and pattern of pulmonary pathology in fatal cases of dengue hemorrhagic fever in Thailand. Int J Tuberc Lung Dis 2005; 9(9):1060.
- 4. Guzmán MG, Alvarez M, Rodríguez R, Rosario D, Vázquez S, Vald s L, Cabrera MV, Kourí G. Fatal dengue hemorrhagic fever in Cuba, 1997. Int J Infect Dis 1999; 3(3):130-5Wills BA, Oragui EE, Dung NM, Loan HT, Chau NV, Farrar JJ, et al. Size and charge characteristics of the protein leak in dengue shock syndrome. J Infect Dis. 2004;190:810–18.
- 5. Wang CC, Liu SF, Liao SC, Lee IK, Liu JW, Lin AS, et al. Acute respiratory failure in adult patients with dengue virus infection. Am J Trop Med Hyg. 2007;77:151–8
- 6. Yeolekar ME, Trivedi TH. Febrile encephalopathy: Challenges in management J Assoc Phys India. 2006;54:845.

- Nazish B, Amanullah A, Munir SM, Ahmad SM, Hussain QS. Hematological and biochemical indicators for the early diagnosis of dengue viral infection. J Coll Phys Surg Pak 2008;5:282-5
- Kuo CH, Tai DI, Chang-Chien CS, Lan CK, Chiou SS, Liaw YF. Liver biochemical tests and dengue fever.Am J Trop Med Hyg. 1992;47:265–70.
- Chin CW. Chest radiographic presentation in patients with dengue hemorrhagic fever; Am J Trop Med Hyg 2007;77:291-6.
- 10. Srikiatkhachorn A, Krautrachue A, Ratanaprakarn W, Wongtapradit L, Nithipanya N, Kalayanarooj S, et al. Natural history of plasma leakage in dengue hemorrhagic fever: a serial ultrasonographic study. Pediatr Infect Dis J. 2007;26:283–90.
- 11. Kularatne SA, Gawarammana IB, Kumarasiri PR. Epidemiology, clinical features, laboratory investigations and early diagnosis of dengue fever in adults: a descriptive study in Sri Lanka. Southeast Asian J Trop Med Public Health. 2005;36:686–92.
- 12. Nimmannitya S, Thisyakorn U, Hemsrichart V. Dengue haemorrhagic fever with unusual manifestations. Southeast Asian J Trop Med Public Health. 1987;18:398–406.

Conflict of interest: None

Funding: None

Cite this Article as: Gautam A, Adesh K, Pleuropulmonary Complication of Dengue: A case report with review of Literature . Natl J Integr Res Med 2018; 9(6):68-71

eISSN: 0975-9840