Central Giant Cell Granuloma of the Maxilla: A Rare Presentation

Sonal Madan*, Shalin Shah**

* Professor, ** P.G. Resident, Department of Oral and Maxillofacial Surgery, College Of Dental Sciences and Research Center, Ahmedabad, Gujarat, India.

Abstract: Giant Cell Granulomas (GCG) are rare tumors affecting the Head and Neck region and other sites of the body. It occurs most commonly in the mandible. The case reported here resembled a wide variety of conditions that led to a misdiagnosis bothon clinical and radiographic examination but was histopathologically diagnosed as CGCG. Wedescribe a case of central giant cell granuloma arising from the maxilla to highlight to the general dental practitioner the importance of histopathology in the diagnosis of this enigmatic lesion. [S Shah, Natl J Integr Res Med, 2018; 9(2):102-105]

Key Words: Central giant cell granuloma, swelling of maxilla, giant cells

Author for correspondence: Shalin Shah, A-105/5th Floor, Aanal Tower, Opp: Devbhoomi Complex, Near Commerce Six Roads, Navrangpura, Ahmedabad-380009, Gujarat, India. E-Mail: dr.sdshah91@gmail.com M: 9033019297

eISSN: 0975-9840

Introduction: Giant cell granulomas (GCG) are rare benign tumors that can affect the head and neck region. GCG comprise 0.1% of all tumors of facial bones. It was first described by Jaffè in 1953. Central giant cell granuloma (CGCG) are defined by the World Health Organization as "an intraosseous lesion consisting of cellular fibrous tissue that contains multiple foci of hemorrhage, aggregations of multinucleated giant cells and occasionally trabeculae of woven bone". 2 CGCG of the jaws mainly occurs in children or in young adults, with a predilection for females. It is more common in the mandible than in the maxilla, and can be confined to the tooth-bearing areas of the jaws. 3 Surgery is the traditional and still most accepted treatment for GCGs. 04The case history reported here presented with a giant cell lesion that involved the right side of the palate.

Case Report: A 41 year old male patient reported to our out-patient department of Oral and Maxillofacial surgery with a chief complain of swelling and difficulty in chewing food from upper right back tooth region since 2 months. Complete case history revealed that the swelling started as small size and progressively increased to the present size over a period of two months. Before one month patient had sought treatment from his family dentist who extracted his 16because of severe mobility but the swelling persisted even after extraction. There was no history of trauma, neurological deficit, and fever, no loss of appetite, nasal discharge or difficulty in swallowing. Patient was systemically healthy. Medical and family histories also not reveal any abnormalities.

Extra oral examination revealed a diffuse oval shaped swelling on the right side of face with ill-defined margins causing slight obliteration of nasolabial fold which results in facial asymmetry. Swelling was about 3*4 cm in size with smooth surface and no change in the color. The overlying skin appears free and normal with no evidence of involvement of facial nerve. Regional lymphadenopathy was absent on palapation. The swelling was firm in consistency and was slight tender on palpation (Figure 1). Mild compressibility can be seen with no reducibility. The swelling had no localized elevation oftemperature. No pus discharge with absence of sinus tract or fistulae.

Intraoral examination shows slightly red expansile mass in the region extending anteroposteriorly from distal side of 13 upto mesial side of 18 and mediolaterally from median raphe and extending on buccal side upto the buccal vestibule of 4*5cm in size. Swelling was not crossing the midline. The swelling had smooth surface which was firm and slightly tender on palpation (Figure 2). The extracted socket 16 was healed with reddened inflamed mucosa with no pus discharge or sinus tract opening. Grade 2 mobility was present with 12, 13 and 18 tooth number. The swellingalso caused slight displacement of the upper right anterior teeth. Patient was not having nasal complain.

Cone Beam Computed tomography (CBCT) scan revealed well defined, well circumscribed hypodense area. The mass extended across the arch from teeth 11 to 17 region. Supero-inferiorly from within right maxillary sinus to alveolar crest and medio-laterally perforating both cortical plates (Figure 3). Displacement of roots of lateral incisorand canine was observed with no resorption of teeth was seen in this case.

Figure 1: Extraoral view showing a diffuse swelling on the right side of the face resulting in facial asymmetry.

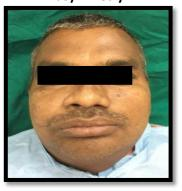

Figure 2: Intraoral view showing swelling in the labial aspect obliterating the labial sulcus and extending palatally.

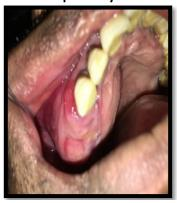

Figure 3: CBCT showing hypodense area in right posterior alveolar region completely obliterating the right maxillary antrum with thinning and destruction of parts of the walls with generalized opacities.

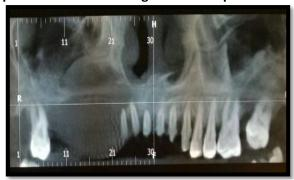

Routine haematological and urine examination were normal. On the basis of clinical and radiological examination a provisional differential diagnosis of Periapical Radicular Cyst, Residual Cyst Adenomatoid Odontogenic Tumor (AOT), Desmoplastic Variant of Ameloblastoma Odontogenic Myxoma, Calcifying Epithelial Odontogenic Cyst (CEOC), Fibrous

Dysplasia, Browns Tumor of Hyperparathyroidism and Central Giant Cell Granuloma was made.

Intraoral aspiration of the lesion was attempted with a20-gauge needle under local anesthesia but it did not vieldany aspirate. After the investigations were carried out, we ruled out radicular cyst, residual cyst, CEOC and fibrous dysplasia. An unproductive aspirate ruled out cystic lesions like radicular cyst and CEOC.The absence of characteristic ground glass appearance in theradiograph and presence of a radiolucent lesion, eliminated fibrous dysplasia fromthe diagnosis. Desmoplastic variant of ameloblastoma was also ruled because it typically presents with out mixedradiolucent and radiopaque appearance within the dense fibrous septa. Negative aspiration did not rule out AOT because this lesion may or may not be associated with aspirate. This lesion was still considered in the differential diagnosis based on the fact that the lesion may appear completely radiolucent or mixed radiolucent а radiopaqueradiographically. Hence based on history, clinical features and investigations we considered AOT and CGCG in our diagnosis.

The case was planned for surgery under general anaesthesia. Through the intraoral approach the lesion was exposed labially from 11 to 17 region and palatally from 23 area to 17 region. Enucleation with extensive curettage+ peripheral ostectomywas done. During surgical procedure, the lesion was found to be communicating with maxillary sinus and involving the right nasal floor. Cystic fluid was not encountered during thesurgery. Good amount of bleeding was encountered during this procedure. Maxillary sinusand palatal region was extensively curetted taking care not to injure the greater palatine vessels while curetting the palatal region. Haemostasis was achieved and the entire curetted area was toileted with betadine. Nasal antrostomy was done and the pack was removed from right nostril after 48hours. The specimen was brown in color and firm in consistency (Figure 4). No signs of recurrence was found in 18 months period of follow up.

Histopathological examination of the surgical specimen confirmed the CGCG diagnosis. In a background rich in multinucleated osteoclastic-like giant cells within a vascular stroma with thin walled capillaries adjacent to the giant cells (5 to 10 nuclei /

eISSN: 0975-9840

cell), a proliferation made of round or spindle cells with mild atypia was seen.

Figure 4: Photograph of the specimen.

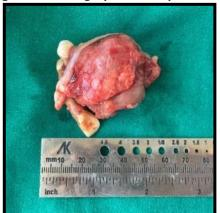

Figure 5:High-power photomicrograph showing an area with numerous multi nucleated giant cells (H/E, x40).

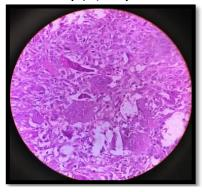

Figure 6: Low-power photomicrograph of CGCG exhibiting few randomly distributed multinucleated giant cells in a stroma that is highly cellular comprising both spindle-shaped and round cells. Ingested RBCs and scanty collagen are seen at places (H/E, x10).

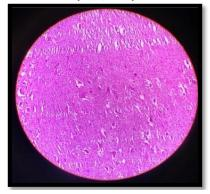

Histologically, the features of CGCG are indistinguishable from brown tumor of hyperparathyroidism and giant cell lesions, but

biochemical tests such as serum calcium, phosphorus, and alkaline phosphatase can be taken into consideration to rule out these lesions. Brown tumor of hyperparathyroidism was excluded bydemonstrating normal levels of serum calcium, phosphorus and alkaline phosphatase levels, thus establishing the diagnosisof Central Giant Cell Granuloma of the maxilla.

Discussion: Giant cell granulomas are benign lesions of the craniofacialskeleton. Giant cell granulomas of the jaw bonesmay be peripheral or central. Peripheral lesions present aspedunculated or sessile lesions on the gingiva while central lesions are endosteal. ²CGCGs are endosteal and arise from within the cortex,5frequently it is only a painless swelling, but growth in some cases is so rapid and the mass canalso rarely erode through bone particularly of the alveolar ridge to produce a soft tissue swelling. It can occur at any age but presents most frequently in the 2nd and 3rd decades. It is twice as frequent infemales. Trauma hasbeen considered as an important etiologic factor in theinitiation of this lesion. The lesions increase by accumulation of tissue which is produced by slow, minute, continuoushemorrhages of multicentric nature due to trauma and somedefect in the capillaries. Despite the fact that thecourse of the disease is considered benign, there still exist some reports inliterature where metastasis has been observed.6

Histologically, these lesions are characterizedby the presence of numerous multinucleated giant cells embedded in a fibro-cellular stroma oftenfound adjacent to blood vessel walls. Central giant cell granuloma is made up of aloose fibrillar connective tissue stroma with many interspersed proliferating fibroblasts and small capillaries. 7,

Central giant cell granuloma of the jaw usually presents as a painless solitaryradiolucent expansion in most of thecases. Some lesions are more destructive witha marked tendency to recur. A more aggressive type of such lesion will require more radicaltreatment. The recurrence rate is reported to be 13–22%, with most treatment failuresmanifesting within the first two years of thetherapy. ⁸The management of CGCG will depend on the clinical and radiographic findings. Generally, curettage of well-defined localized lesions is associated with a low rate of recurrence. In extensive lesionswith radiographic evidence of

pISSN: 2230 - 9969

perforation of cortex, a moreradical excision is mandatory. The medical management of CGCG as an adjunct to surgery includes treatment with steroids or calcitonin which inhibits osteoclastic activity. Harris was the first to report on the use of synthetic human calcitonin as a therapy for CGCG. In a study on 4 patients, a total remission of the lesions was obtained. Interferon-alpha appears useful in the management of aggressive CGCG, presumably due to its anti-angiogenic effects. Bisphosphonates have been administered intravenously in CGCG with promising results.

The clinical behavior of this lesion is quite variable and difficult to predict. Hence we suggest that CGCG should also be considered in the differential diagnosis of the swellings in maxillary posterior area even though it has a marked propensity to occur in the mandibular posterior area.⁸

Conclusion:CGCG of maxilla is very rare and constitutes a diagnostic challenge. This site seems to be associated with an aggressive behavior based on the high incidence of bone erosion and recurrence. Radical surgery appears to be the gold standard for treatment with no evidence related to adjuvant treatment or other treatment modalities.

References:

- Khoueir N, Mhawej R, Ghorra C et al. Giant cell granuloma: report of a rare location in the hard palate and review of the literature. ActaOto-Laryngologica Case Reports. Vol. 2, No. 1, 68–72 2017.
- 2. Sholapurkar A, Pai K, Ahsan A. Central giant cell granuloma of the anterior maxilla. Indian J Dent Res, 19(1), 2008.
- 3. Kruse-Losler B, Diallo R, Gaertner C et al. Central giant cell granuloma of the jaws: a clinical, radiologic and histopathologic study of 26 cases. Oral Surg Oral Med Oral Pathol Oral RadiolEndod 2006; 101:346-54.
- 4. Ciorba A, altissimi G and giansanti M. Giant cell granuloma of the maxilla: case report. ActaOtorhinolaryngolltal 24, 26-29, 2004.
- Hernandez H, Lewiss R, Yousem D et al. Central giant cell granuloma of the hard palate. Otolaryngology Head and Neck Surgery, Volume 118 Number 6 June 1998.
- 6. Garg P, Jain J, De N. A central giant cell granuloma in posterior part of maxilla a case report.

eISSN: 0975-9840

- International Journal of Surgery Case Reports, Volume 30, 2017, 222-225.
- 7. Shrivastava S, Samadi F, Priya S et al. Central giant cell granuloma of the jaw bones: a review. Journal of Dental Sciences 2012; 1(2): 11-15.
- 8. Ebrahimi H, Yazdani J, Pourshahidi S et al. Central Giant Cell Granuloma of the PosteriorMaxilla: A Case Report. JODDD, Vol. 2, No. 2 Spring 2008.
- Lange J, Hans P. Van Den Akker H and Van Den Berg H. Central giant cell granuloma of the jaw: a review of the literature with emphasis on therapy options. Oral Surg Oral Med Oral Pathol Oral RadiolEndod 2007; 104:603-15.

Conflict of interest: None

Funding: None

Cite this Article as: S Madan, S Shah. Central Giant Cell Granuloma of the Maxilla: A Rare Presentation. Natl J Integr Res Med 2018; 9(2):102-105

105