

Global Journal of Medicine and Public Health www.gimedph.org

Primary pulmonary non hodgkin's T cell lymphoma

Santosh Kumar¹, S Saheer², Nautiyal RG³, Ghulam Hassan⁴, Rashmi Upadhyay⁵.

1: Professor, 2: Junior Resident, 3. Associate Professor, 4: Post-doctoral Trainee, 5. Junior Resident, Department of Pulmonary Medicine, CSM Medical University (Erstwhile KGMC) and Sushila Tiwari Memorial Medical College UP, Lucknow, India

ABSTRACT

A 55-year-old female presented with history of fever, dry cough and right sided chest pain of two months duration. Radiological examination revealed a soft tissue attenuated lesion involving right middle lobe. Immuno histochemical analysis leads to the diagnosis of Non Hodgkin's T-cell Lymphoma. The rarity of this disorder and its good clinical and radiological response to chemotherapy prompted us to report this case

Key-words: Lymphoma, Lung Mass, Lung Neoplasm's, Pulmonary Lymphoma, Primary pulmonary lymphoma, Non Hodgkin's Lymphoma,

Corresponding Author: Santosh Kumar, Professor, Department of Pulmonary Medicine

C.S.M. Medical University, U.P., Lucknow (U.P.) 226003, India

E-mail – skumarchest@yahoo.com

Funding: None

Conflict of interest: None

Introduction:

Primary pulmonary lymphoma is defined as clonal ly mphoid proliferation affecting one or both lungs (par enchyma and/or bronchi) in a patient with no detecta ble extrapulmonary involvement at diagnosis or durin g the subsequent 3 months.¹ This is very rare and repr esent 3-4% of extranodal, less than 1% of nonand only Hodgkin's lvmphoma 0.5 -1% of primary pulmonary malignancies.² Fifty -eight to 87% of cases of this extremely uncommon disease are low-grade B-cell lymphomas and 11-19% are hig h-grade or large B-cell lymphomas.³ Non Bcell lymphoma that is Τ. cell and natural killer (NK) cell lymphomas involvin g the lung parenchyma are rarely reported and the tru e incidence is unknown.³ Here we report a case of T cell primary pulmonary lymphoma in a 55-year-old f emale who presented to us with lung mass.

Case History:

A 55-year-old non-smoker female was admitted to pu lmonary medicine department with complaints of fev er, dry cough and right sided chest pain of two month s duration. She had normal haematological and bioch

emical parameters. Her admission chest radiograph s howed a homogeneous mass shadow in the right mid dle and lower zones [Figure 1]. As chest radiograph was inconclusive a computed tomography (CT) of th orax was done that revealed a large lobulated soft tiss ue attenuated lesion measuring 10×9.5×8 cm in the ri ght middle lobe with necrosis [Figure 2]. There was n o mediastinal or hilar lymph adenopathy. Her sputum was negative for both acid fast bacilli as well as for m alignant cells. Diagnostic bronchoscopy was within n ormal limits, bronchoalveolar lavage was negative for acid fast bacilli and malignant cells and transbronchia l lung biopsy was inconclusive. Finally, a CT guided transthoracic needle biopsy of the mass lesion was performed. The histologic examination of the biopsy specimen showed tumour cells arranged in sheets with hyperchromatic nuclei with minimal cytoplasm and high nucleo-cytoplasmic ratio [Figure 3]. Immunohistochemical staining showed tumour cell positivity for CD3 [Figure 4a] and LCA [Figure 4b], negativity for CD20, CD30 and CD56. As CD3 is a T-cell marker (CD20 and CD56 are markers of B and NK cells, respectively) the present malignant lymphoma belongs to the T-cell lineage. So, the final

pathologic diagnosis was peripheral T-cell lymphoma. We intensely searched for lymphoma at other sites and even the bone marrow study was performed but, both of these were normal. Patient was started on systemic chemotherapy (CHOP regimen) and after four cycles of chemotherapy patient showed good clinical and radiological improvement [Figure 5]. Currently she is under our regular follow up.

Discussion:

Malignant lymphomas may involve the lung in three ways: by haematogenous dissemination of non-Hodgkin's lymphoma or Hodgkin's disease, by contiguous invasion from a hilar or mediastinal site of nodal lymphoma and by primary pulmonary involvement.³ The majority of the non-Hodgkin's lymphoma that originate in the lung are of B-cell lineage. The World Health Organization has divided peripheral T-cell lymphomas into two main categories: precursor T-cell neoplasms, which include precursor T-lymphoblastic lymphoma/ leukemia and peripheral T-cell neoplasm.⁴ There is usually no sex predilection and the patient's age ranges from second to ninth decade of life. About half of these patients are asymptomatic at presentation. If symptoms are present, usually these are non-specific with slight predominance of respiratory complaints such as cough, dyspnoea, chest pain and hemoptysis.³ The disease is most often diagnosed on radiological screening. The roentgenographic appearance of pulmonary lymphoma is usually as an alveolar mass or infiltrate with ill defined margins and air bronchograms.⁵ For most of the cases diagnosis is made by surgical intervention either by thoracotomty or video-assisted thoracoscopic surgery, but in our case we were able to reach a diagnosis by transthoracic needle biopsy. The treatment regimens for the subtypes of peripheral T-cell lymphoma include CHOP (cyclophosphamide, doxorubicin, vincristine and prednisone) or EPOCH (etoposide added to CHOP) based systemic chemotherapy. The prognosis of peripheral T-cell lymphoma is poor compared to B-cell lymphoma⁶ and the patients usually succumb to life threatening complications that include infections and hypercalcemia⁷. Our case was very unique as it was peripheral T-cell non Hodgkin's lymphoma presenting as a lung mass with central necrosis. There was no disease involvement at any other site on the detailed work up and the patient showed good clinical and radiological response to chemotherapy probably because of early diagnosis of disease.

References:

 Freeman C, Berg JW, Cutler SJ. Occurrence and prognosis of extranodal lymphomas. Cancer 1972; 29:252–260.

- 2. L'Hoste RJ Jr, Filippa DA, Lieberman PH, Bretsky S.Primary pulmonary lymphomas. A clinicopathologic analysis of 36 cases. Cancer 1984; 54:1397–1406.
- Cadranel J, Wislez M, Antoine M. Primary pulmonary lymphoma. Eur Respir J 2002; 20:750–762
- Lee HJ, Im JG, Goo JM, Kim KW, Choi BI, Chang KH, *et al.* Peripheral T-cell lymphoma: spectrum of imaging findings with clinical and pathologic features. Radiographics 2003; 23:7-26
- Habermann TM, Ryu JH, Inwards DJ, Kurtin PJ. Primary pulmonary lymphoma. Semin Oncol 1999; 26:307-315.
- 6. Kim JH, Lee SH, Park J, Kim HY, Lee SI, Park JO, *et al.* Primary pulmonary non-Hodgkin's lymphoma. Jpn J Clin Oncol 2004; 34:510-514
- Melnyk A, Rodriguez A, Pugh WC, Cabannillas F. Evaluation of the Revised European-American Lymphoma classification confirms the clinical relevance of immunophenotype in 560 cases of aggressive non-Hodgkin's lymphoma. Blood 1997; 89:4514-4520.

Figure 1: Initial chest radiograph showing homogeneous opacity in the right middle and lower zone (arrow).

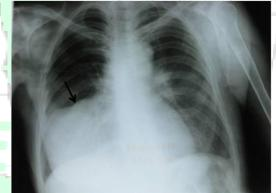

Figure2: Computed tomography showing soft tissue attenuated lesion in the right middle lobe (black arrow) measuring $10 \times 9.5 \times 8$ cm with necrosis (white arrow).

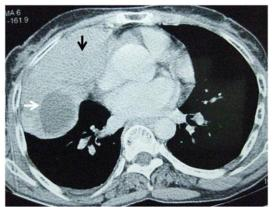

Figure 3: Photomicrograph of percutaneous trans thoracic needle biopsy of mass lesion showing round cell tumour in sheets with moderate degree of nuclear pleomorphism. (Hematoxylin and Eosin $\times 200$).

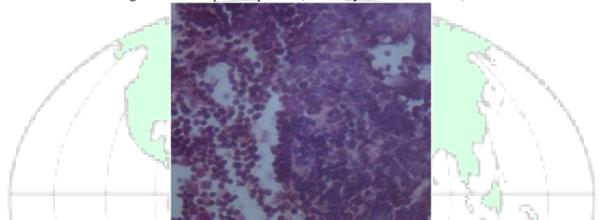

Figure 4: Immunohistochemical staining of tumour cells showing positivity for CD 3 (a) and LCA (b) (Hematoxylin and $eosin \times 100$).

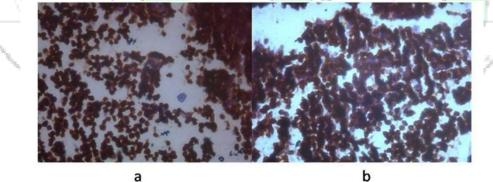

Figure 5: Computed tomography obtained after four cycles of chemotherapy showing radiological decrease in size of mass lesion (arrows).



